ID CASE



Correction of Linezolid-Induced Myelotoxicity After Switch to Tedizolid in a Patient Requiring Suppressive Antimicrobial Therapy for Multidrug-Resistant *Staphylococcus epidermidis* Prosthetic-Joint Infection

Tristan Ferry,^{12,3,4} Cécile Batailler,^{23,4,5} Anne Conrad,^{12,3,4} Claire Triffault-Fillit,^{13,4} Frédéric Laurent,^{23,4,6} Florent Valour,^{12,3,4} and Christian Chidiac^{1,2,3,4}, on behalf of the Lyon BJI Study Group

¹Service de Maladies Infectieuses, Hôpital de la Croix-Rousse, Hospices Civils de Lyon, France; ²Université Claude Bernard Lyon 1, France; ³Centre International de Recherche en Infectiologie, CIRI, Inserm U1111, CNRS UMR5308, ENS de Lyon, UCBL1, France; ⁴Centre Interrégional de Référence des Infections Ostéo-articulaires Complexes (CRIOAc Lyon), Hospices Civils de Lyon, France; ⁵Service de Chirurgie Orthopédique, Hôpital de la Croix-Rousse, Hospices Civils de Lyon, France; ⁶Laboratoire de Bactériologie, Institut des Agents Infectieux, Hôpital de la Croix-Rousse, Hospices Civils de Lyon, France

A 71-year-old man (85 kg) has a past history of vitiligo, ischemic myocardiopathy, and bilateral knee arthroplasties. A 1-stage exchange of the right prosthetic-joint infection (PJI) was done in 2016 for a mechanical prosthetic loosening. A massive constrained prosthetic joint was used to compensate for the bone loss (Supplementary Figure S1A). Iterative postoperative dislocations were followed by occurrence of a fistula in January 2017 and prosthetic loosening (Supplementary Figure S1B) without any pain. Because it was impossible to imagine a 2-stage exchange, a debridement and implant retention (DAIR) procedure followed by suppressive antimicrobial therapy was proposed. Daptomycin (700 mg/day) and ceftaroline (1200 mg/ day) were prescribed after the surgery. A multidrug-resistant Staphylococcus epidermidis, which is only susceptible to daptomycin, vancomycin, fosfomycin, and linezolid, was found in culture from all operative samples. After 6 weeks of intravenous antimicrobial therapy, 600 mg of linezolid bid was prescribed in August 2017. Concomitant medications were ramipril, bisoprolol, furosemide, and aspirin. Under therapy, the patient experienced a progressive decrease of hemoglobin and hematocrit

Open Forum Infectious Diseases®

DOI: 10.1093/ofid/ofy246

(without decrease of white blood cells or platelets). Five months after linezolid introduction, the patient developed asthenia related to anemia, with a decrease of hemoglobin to 65 mg/dL, and without leucopenia or thrombocytopenia (Figure 1). The patient did not take any treatment with potential bone marrow toxicity, except linezolid. The patient has no other adverse drug reactions. A blood transfusion (2 bags) was performed, which led to an immediate increase of the hemoglobin level to 84 mg/ dL, and linezolid was switched to 200 mg of tedizolid once a day. In May 2018, 9 months after the DAIR surgery and 4 months after the switch, the patient was perfectly fine, walked despite rupture of the right knee extensor apparatus (video S2), without any pain, without any local signs of relapse (Supplementary Figure S1C), without clinical signs of neuropathy, and he experienced a continuous increase of the hemoglobin to 14 mg/dL under tedizolid therapy. No other treatment was changed or introduced.

Suppressive antimicrobial therapy (ie, indefinite chronic oral treatment with antibiotics) is an option for patients with chronic PJI, especially for elderly patients [1, 2]. The decision to offer chronic suppressive therapy must take into account the individual circumstances of the patient including the functional status, the risk of a further exchange revision, the risk of amputation, and the drug susceptibility of the pathogen. The most frequently used drugs are amoxicillin (mainly for streptococcal and enterococcal PJI), sulphamethoxazole-trimethoprim, fluoroquinolones, and doxycycline (mainly for staphylococcal and Enterobacteriaceae PJI) [1-3]. In patients with multidrug-resistant staphylococcal PJI, there are often very few options, including off-labeled antibiotics such as pristinamycin or linezolid. Pristinamycin in an oral streptogramin antibiotic made up of 2 synergistic but structurally unrelated components, pristinamycin IA and pristinamycin IIA, that remains active on multidrug-resistant staphylococci [2, 4]. Pristinamycin, available only in France and in Australia, needs at least 3 doses in a day, and it is frequently associated with a poor digestive tolerance. We can also imagine that intravenous dalbavancin, with injection every 8 weeks as suppressive therapy, could be an emergent treatment option in such patients in the future. Linezolid is an oxazolidinone drug active against a wide range of Gram-positive bacteria, but it induced myelotoxicity including anemia and thrombocytopenia after weeks to months of treatment. Tedizolid is a new oxazolidinone drug currently approved for the treatment of skin and soft tissue infections, at the dose of 200 mg once a day for 6 days. Based on the results of the clinical trials that assessed the noninferiority of tedizolid (200 mg/ day for 6 days) versus linezolid (600 mg bid during 10 days) in acute skin and soft tissue infections, a lower incidence of myelotoxicity was observed [5]. Moreover, preclinical data showed a

Received 23 May 2018; editorial decision 14 September 2018; accepted 20 September 2018. Correspondence: T. Ferry, MD, PhD, Service de Maladies Infectieuses et Tropical, Hôpital de la Croix-Rousse, 93 Grande rue de la Croix-Rousse, 69004 Lyon (tristan.ferry@univ-lyon1.fr).

[©] The Author(s) 2018. Published by Oxford University Press on behalf of Infectious Diseases Society of America. This is an Open Access article distributed under the terms of the Creative Commons Attribution License (http://creativecommons.org/licenses/by/4.0/), which permits unrestricted reuse, distribution, and reproduction in any medium, provided the original work is properly cited.

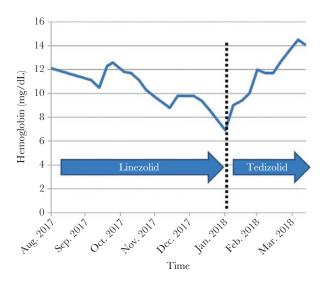

Figure 1. Hemoglobin during time, with continuous decrease under linezolid therapy, followed by a continuous increase after the switch to tedizolid.

potential for a lower toxicity, which could be explained by the once-daily administration, that might allow a recovery period in mitochondrial toxicity [6, 7]. Few case reports (n = 5) have been published about patients who received prolonged tedizolid treatment. Those patients were treated for mycobacterial infections, abscesses, or chronic vascular graft infections [8-10]. To the best of our knowledge, this is the first case of a patient with PJI receiving prolonged tedizolid as suppressive therapy. Our patient presented with recurrent multidrug-resistant S epidermidis PJI, and oxazolidinone was the only treatment option. Because the patient developed significant myelotoxicity, we switched from linezolid to tedizolid and the myelotoxicity reversed, without any clinical signs of toxicity. This phenomenon has already been described in patients receiving tedizolid after linezolid, although a subsequent decline of hemoglobin level leading to tedizolid interruption was also observed in 1 patient [8].

CONCLUSIONS

Because tedizolid is an easy-to-take drug that may have less myelotoxicity potential than linezolid, it is a promising option for patients with multidrug-resistant staphylococci who require suppressive antimicrobial therapy. However, the limited experience with this drug and the very high price of the molecule (1 year's supply of tedizolid is approximately \$127000 in the United States, €75000 in France) limit the large use of tedizolid in this indication.

Supplementary Data

Supplementary materials are available at *Open Forum Infectious Diseases* online. Consisting of data provided by

the authors to benefit the reader, the posted materials are not copyedited and are the sole responsibility of the authors, so questions or comments should be addressed to the corresponding author.

Acknowledgments

Lyon Bone and Joint Infection Study Group: Coordinator: Tristan Ferry; Infectious Diseases Specialists - Tristan Ferry, Florent Valour, Thomas Perpoint, André Boibieux, François Biron, Patrick Miailhes, Florence Ader, Agathe Becker, Sandrine Roux, Claire Triffault-Fillit, Anne Conrad, Alexie Bosch, Fatiha Daoud, Johanna Lippman, Evelyne Braun, and Christian Chidiac; Surgeons - Sébastien Lustig, Elvire Servien, Romain Gaillard, Antoine Schneider, Stanislas Gunst, Cécile Batailler, Michel-Henry Fessy, Yannick Herry, Anthony Viste, Philippe Chaudier, Cyril Courtin, Lucie Louboutin, Sébastien Martres, Franck Trouillet, Cédric Barrey, Francesco Signorelli, Emmanuel Jouanneau, Timothée Jacquesson, Ali Mojallal, Fabien Boucher, Hristo Shipkov, and Joseph Chateau; Anesthesiologists - Frédéric Aubrun, Mikhail Dziadzko, and Caroline Macabéo; Microbiologists -Frederic Laurent, Céline Dupieux, Jérôme Josse, and Camille Kolenda; Imaging - Fabien Craighero, Loic Boussel, and Jean-Baptiste Pialat; Nuclear Medicine - Isabelle Morelec, Marc Janier, and Francesco Giammarile; Pharmacokinetics/Pharmacodynamics (PK/PD) Specialists - Michel Tod, Marie-Claude Gagnieu, and Sylvain Goutelle; Clinical Research Assistant - Eugénie Mabrut.

Potential conflicts of interest. T. F. is a consultant for Pfizer, Debiopharma, MaaT Pharma, and Sanofi R&D; he was speaker for MSD, Pfizer, and Correvio; and he received travel grants from Pfizer and Astellas. All authors have submitted the ICMJE Form for Disclosure of Potential Conflicts of Interest. Conflicts that the editors consider relevant to the content of the manuscript have been disclosed.

References

- Osmon DR, Berbari EF, Berendt AR, et al. Diagnosis and management of prosthetic joint infection: clinical practice guidelines by the Infectious Diseases Society of America. Clin Infect Dis 2013; 56:e1–25.
- Prendki V, Ferry T, Sergent P, et al. Prolonged suppressive antibiotic therapy for prosthetic joint infection in the elderly: a national multicentre cohort study. Eur J Clin Microbiol Infect Dis 2017; 36:1577–85.
- Pradier M, Robineau O, Boucher A, et al. Suppressive antibiotic therapy with oral tetracyclines for prosthetic joint infections: a retrospective study of 78 patients. Infection 2018; 46:39–47.
- Reid AB, Daffy JR, Stanley P, Buising KL. Use of pristinamycin for infections by gram-positive bacteria: clinical experience at an Australian hospital. Antimicrob Agents Chemother 2010; 54:3949–52.
- Shorr AF, Lodise TP, Corey GR, et al. Analysis of the phase 3 ESTABLISH trials of tedizolid versus linezolid in acute bacterial skin and skin structure infections. Antimicrob Agents Chemother 2015; 59:864–71.
- Flanagan S, McKee EE, Das D, et al. Nonclinical and pharmacokinetic assessments to evaluate the potential of tedizolid and linezolid to affect mitochondrial function. Antimicrob Agents Chemother 2015; 59:178–85.
- Milosevic TV, Payen VL, Sonveaux P, et al. Mitochondrial alterations (inhibition of mitochondrial protein expression, oxidative metabolism, and ultrastructure) induced by linezolid and tedizolid at clinically relevant concentrations in cultured human HL-60 promyelocytes and THP-1 monocytes. Antimicrob Agents Chemother 2018; 62:pii: e01599-17.
- Yuste JR, Bertó J, Del Pozo JL, Leiva J. Prolonged use of tedizolid in a pulmonary non-tuberculous mycobacterial infection after linezolid-induced toxicity. J Antimicrob Chemother 2017; 72:625–8.
- Khatchatourian L, Le Bourgeois A, Asseray N, et al. Correction of myelotoxicity after switch of linezolid to tedizolid for prolonged treatments. J Antimicrob Chemother 2017; 72:2135–6.
- Nigo M, Luce AM, Arias CA. Long term use of tedizolid as suppressive therapy for recurrent methicillin-resistant *Staphylococcus aureus* graft infection. Clin Infect Dis 2018; 66:1975–6.